Eye

- Sclera
- Choroid
- Retina
- Cornea
- Pupil

- Iris
- Lens
- Macula
- Fovea
- Aqueous Humor
- Vitreous Humor



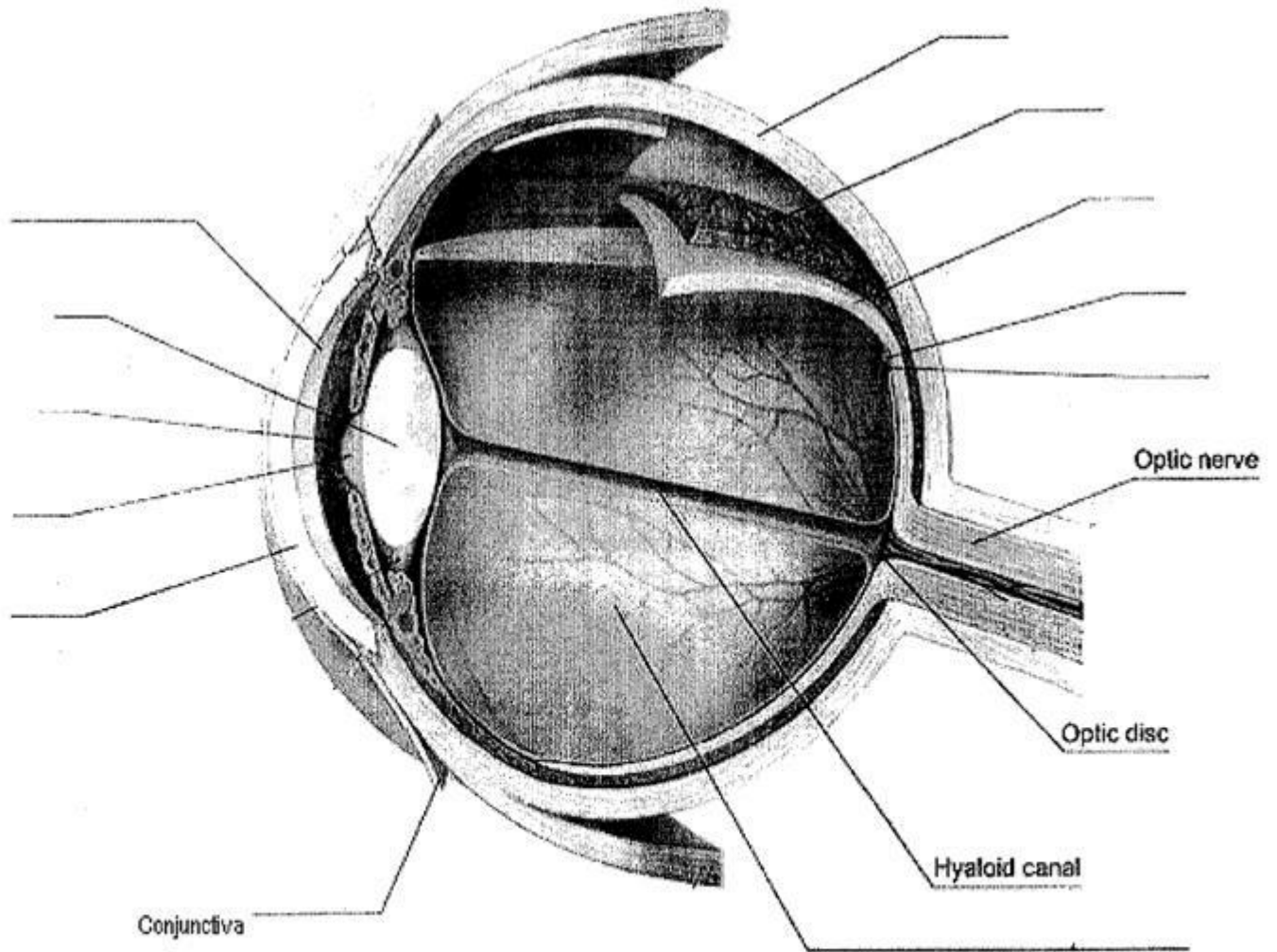

External Ear

- Auricle
- External Auditory Canal

Middle Ear

- Tympanic Membrane
- Malleus
- Incus
- Stapes
- Eustachian Tube

Inner Ear

- Oval Window
- Round Window
- Cochlea
- Semicircular Canals



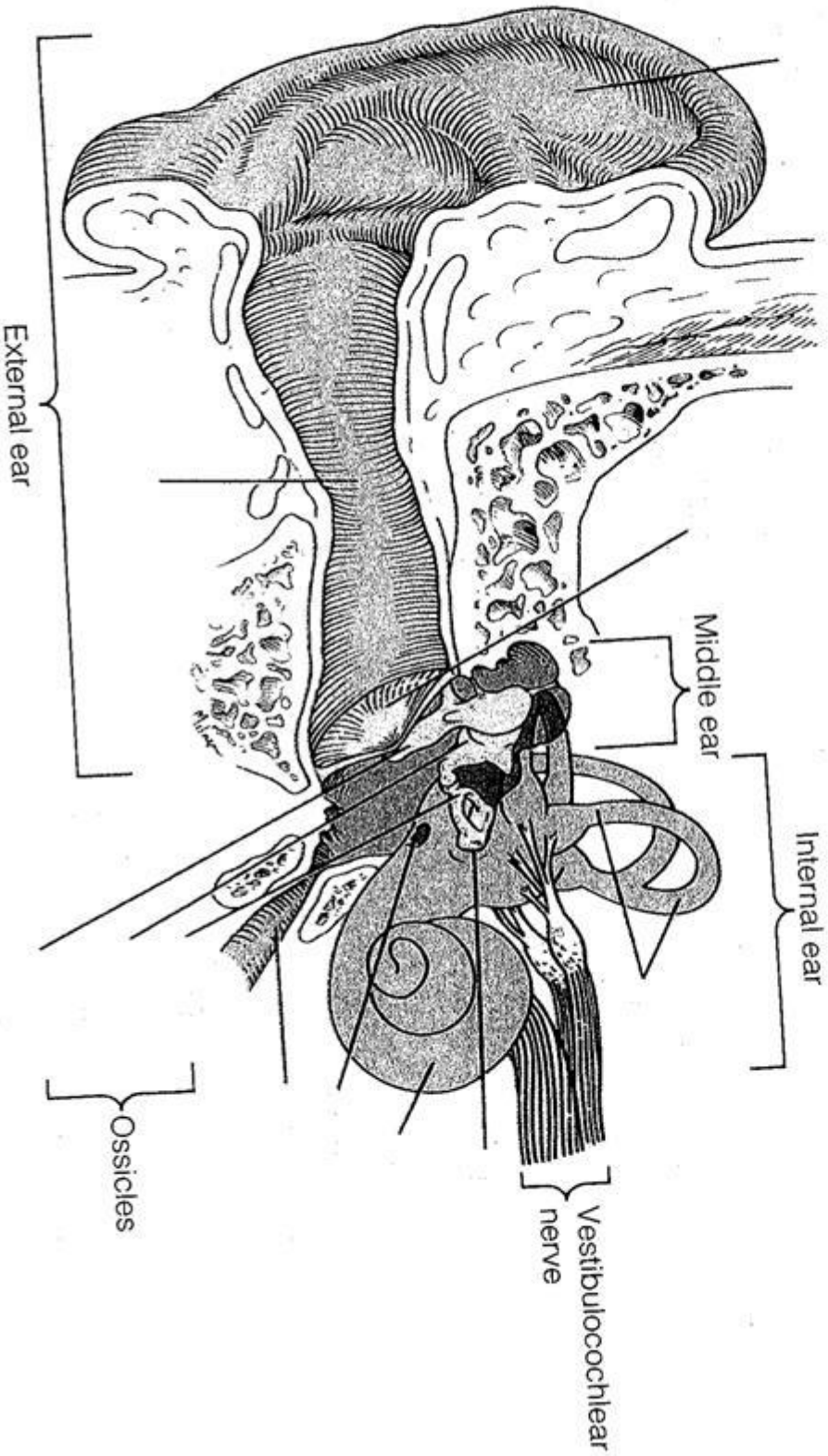

NOSE

- Olfactory Bulb
- Olfactory Nerves
- Cilia
- Smell Receptor
- Olfactory Epithelium



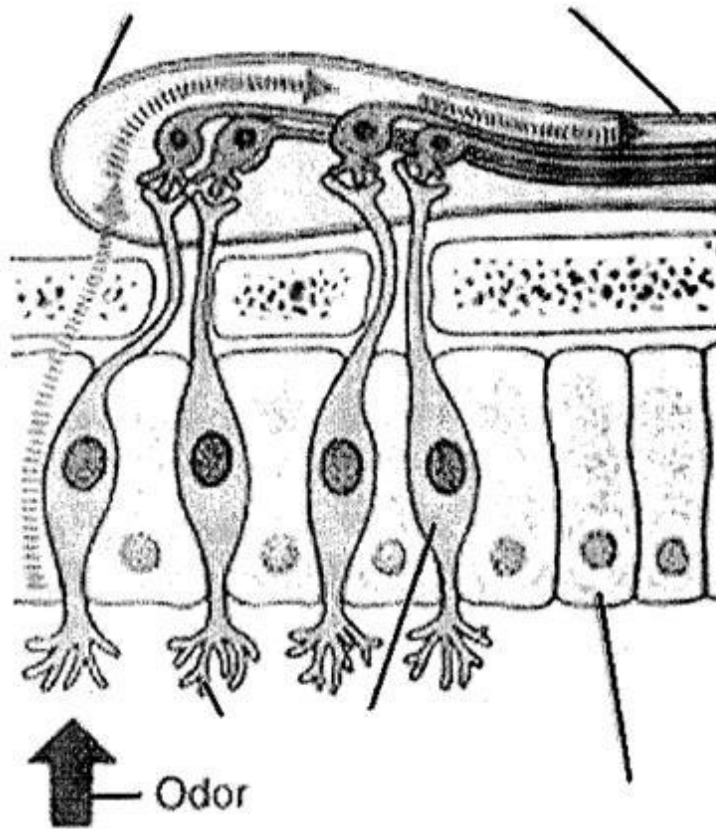

Taste

- Gustatory Cells (Taste Cells)
- Taste Pore
- Nerve Fibers
- Taste Hair
- Supporting Cells



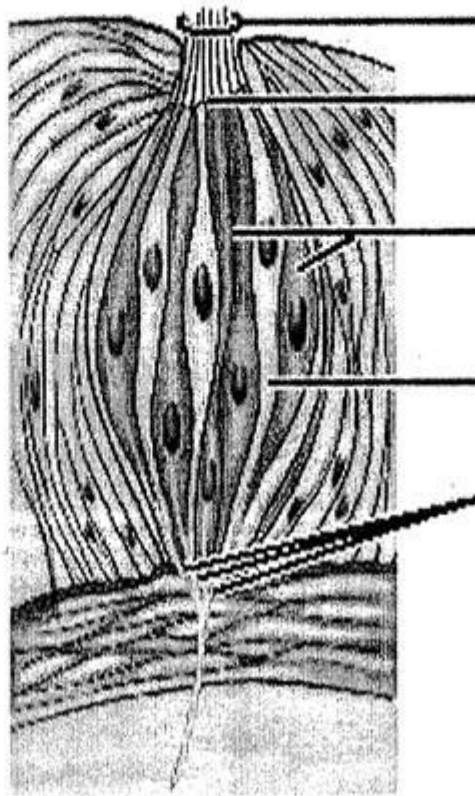

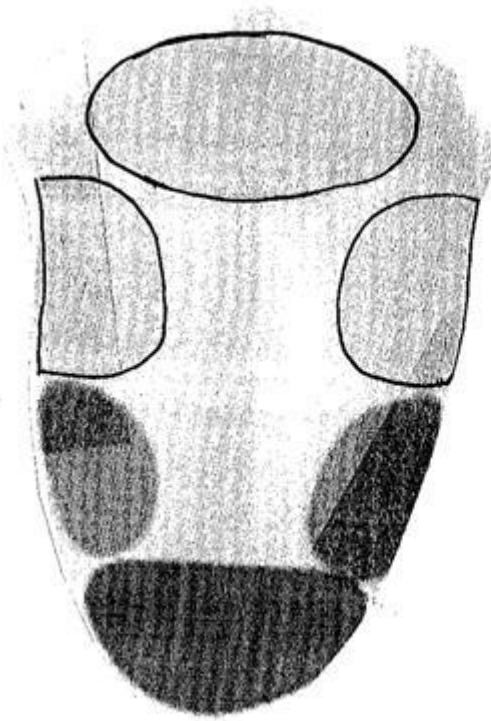

- Sweet
- Salty
- Bitter
- Sour