Right lateral view of head and neck and anterior view of chest, abdomen, and pelvis

Organs of the Digestive System, Fig# 24.1

© 1996 HarperCollinsCollegePublishers



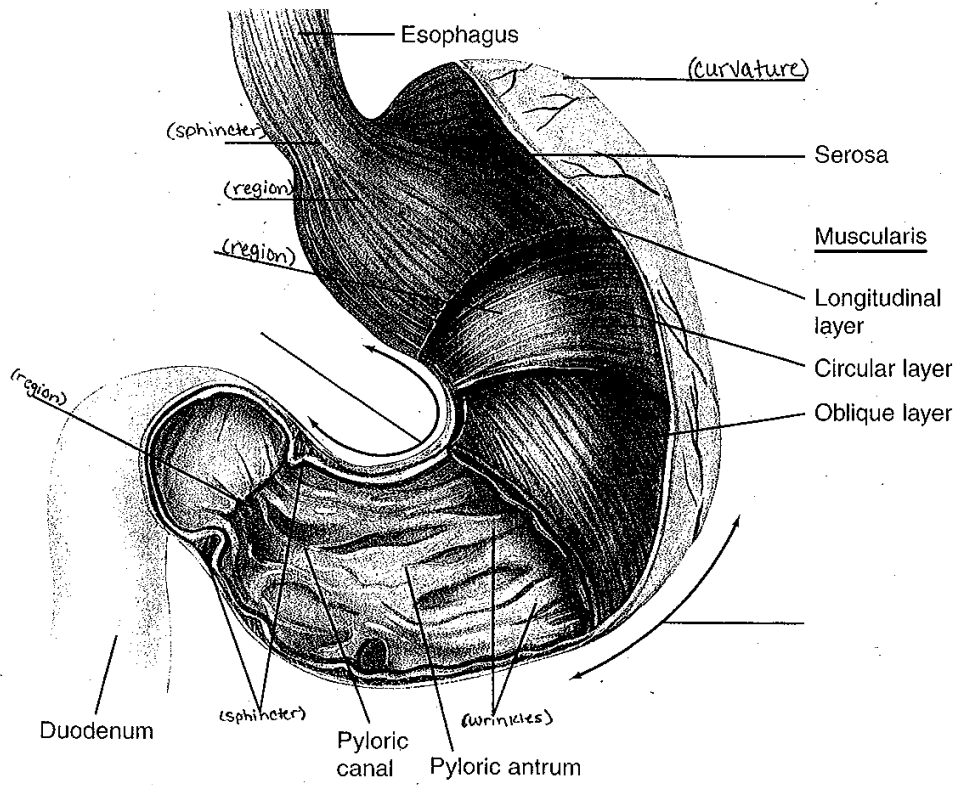

External and Internal Anatomy of the Stomach, Anterior view, Fig# 24.11a
© 1996 HarperCollinsCollegePublishers

